

Case report

Long-term Follow up of Congenital Adrenal Hyperplasia Patients with Hyponatremia

Jun Hyuk Song, M.D., Kyu Ha Lee, M.D., Sung Do Kim, M.D. and Byoung Soo Cho, M.D.

Department of Pediatrics, Kyunghee University College of Medicine, Seoul, Korea

Congenital adrenal hyperplasia (CAH) caused by 21-hydroxylase deficiency is an autosomal recessive disease, which leads to cortisol and aldosterone deficiency and hyperandrogenism. Typical medical treatment includes oral glucocorticoid and mineralocorticoid administration to suppress adrenal androgens and to compensate for adrenal steroid deficiencies. However, some patients stopped taking medicine without the doctor's consent. Among these patients, four cases of CAH patients showing the presence of hyponatremia as an initial electrolyte disorder were found with adrenal adenoma. Hypersecretion of adrenocorticotrophic hormone and chronic poor compliance to therapy appears to be associated with the development of the adrenal tumor. Two cases were managed with adrenalectomy because of increasing adrenal tumor size and virilization. Whereas the other two cases did not increase in size and were observed without adrenalectomy. Therefore, it is important that patients with CAH maintain steroid medication to avoid the appearance of adrenal tumor.

Key Words : Congenital adrenal hyperplasia, 21-hydroxylase deficiency, Hyponatremia, Adrenal tumor

Introduction

Congenital adrenal hyperplasia (CAH) is caused by defects in various enzymes necessary for cortisol synthesis. 90-95% of CAH cases are caused by 21-hydroxylase deficiency (21-OHD). In patients with 21-OHD, poor synthesis of cortisol results in chronic stimulation of the adrenal cortex. This results in overproduction of cortisol precursors. Some of these precursors are shunted into the androgen synthetic pathway, causing signs and symptoms of androgen excess, including ambiguous genitalia in females and rapid somatic growth with accelerated skeletal maturation in both sexes¹⁾.

Since the discovery of cortisone in the 1950s, CAH has been managed effectively, and the clinical course of the disease has markedly improved²⁾. Typical medical treatment consists of oral glucocorticoid and mineralocorticoid administration in order to compensate for adrenal steroid deficiencies and to suppress adrenal androgens.

Herein, we report four cases of patients who were diagnosed as having CAH. They have been managed with hydrocortisone and fludrocortisone. But the patients stopped taking medicine without the doctor's consent. Thereafter, adrenal masses were found by abdominal computed tomography (CT) scan in all four cases. Recent reports reveal a high appearance of small tumors in patients with untreated CAH and most adrenal masses in children with CAH are benign³⁻⁵⁾. Two of our four cases were managed with adrenalectomy because of increasing adrenal mass size and virilization. The size of the other two cases did not increase. So they were treated conservatively without

Received November 5, 2007. Accepted November 23, 2007.

Corresponding author: Byoung Soo Cho, M.D.

Department of Pediatrics, Kyunghee University College of Medicine, Kyunghee Medical Center, 1 Hoegi-dong, Dongdaemoongu, Seoul, 130-702, Korea

Tel: +82-2-958-8279 Fax: +82-2-967-1382

E-mail: bscho@dreamwiz.com

adrenalectomy.

Case Report

Clinical features of 4 patients are shown in Table 1.

1. Case 1

A male neonate who presented with severe vomiting at 15 days of life was brought to medical attention. He was first admitted to a local hospital where his symptoms improved. However severe vomiting recurred after he was discharged and he was brought to Kyunghee medical center. Laboratory evaluation

Table 1. Clinical Features of Congenital Adrenal Hyperplasia Patients

	Case			
	1	2	3	4
Sex	Male	Female	Female	Male
Age (years)	21	17	12	17
Genitalia at birth	Normal	Ambiguous genital Hypertrophic clitoris Uterus (+)	Ambiguous genital Hypertrophic clitoris Uterus (+)	Normal
Skin pigmentation	(+)	(-)	(-)	(+)
Chromosome	46XY	46XX	46XX	46XY
Virilization	(-)	Pubic & axillary hair Male voice Tanner stage V at 11 years old	Pubic & axillary hair Menstruation Tanner stage III at 7 years old	Pubic hair & large penis Tanner stage IV at 10 years old
Vomiting history during infancy	(+)	(-)	(-)	(+)
Electrolyte				
Na (mEq/L)	109	127	137	119
K (mEq/L)	4.8	4.9	5.7	7.6
Cl (mEq/L)	98	76	113	90
17-hydroxyprogesterone (mg/mL)	165	167.3	946	831
Testosterone (ng/mL)	2.2	3.96	6.11	> 20
Cortisol (µg/dL)	18.5	45.5	21.9	6.9
ACTH (pg/ml)	37.9	1,812	81.7	1,253.1
PRA (ng/ml)	13.9	2.4	35.2	3.45
Aldosterone (pg/mL)	574	659	801	398
Height (cm)	148 at 21 years (<3 percentile)	145 at 17 yaers (<3 percentile)	149 at 12 years (50 percentile)	145 at 17 yaers (<3 percentile)
Bone age	16 years (when 12 years old)	9 years (when 3 years old)	11 years (when 4 years old)	17 years (when 10 years old)
Abdominal CT for adrenal mass (cm)	At 18 years old Rt.: 2.4×1.3 Lt.: 2.7×1.7 3.3×1.9 At 20 years old Rt.: 3.0×1.8 Lt.: 3.3×2.4 3.0×2.6	At 11 years old Rt.: 3.0×4.0	At 11 years old Adrenal hyperplasia, both No adrenal mass	At 11 years old Rt.: 1.1×1.2 Lt.: 2.0×1.4 1.2×1.3 At 14 years old no change of adrenal mass
Clitoroplasty & vaginoplasty	(-)	(+) at 3 years old	(+) at 4 years old	(-)
Adrenalectomy	(+) due to increasing adrenal mass at 20 years old	(+) due to an virilization at 12 years old	(-)	(-)

PRA, plasma renin activity; ACTH, adrenocorticotrophic hormone; CT, computed tomography



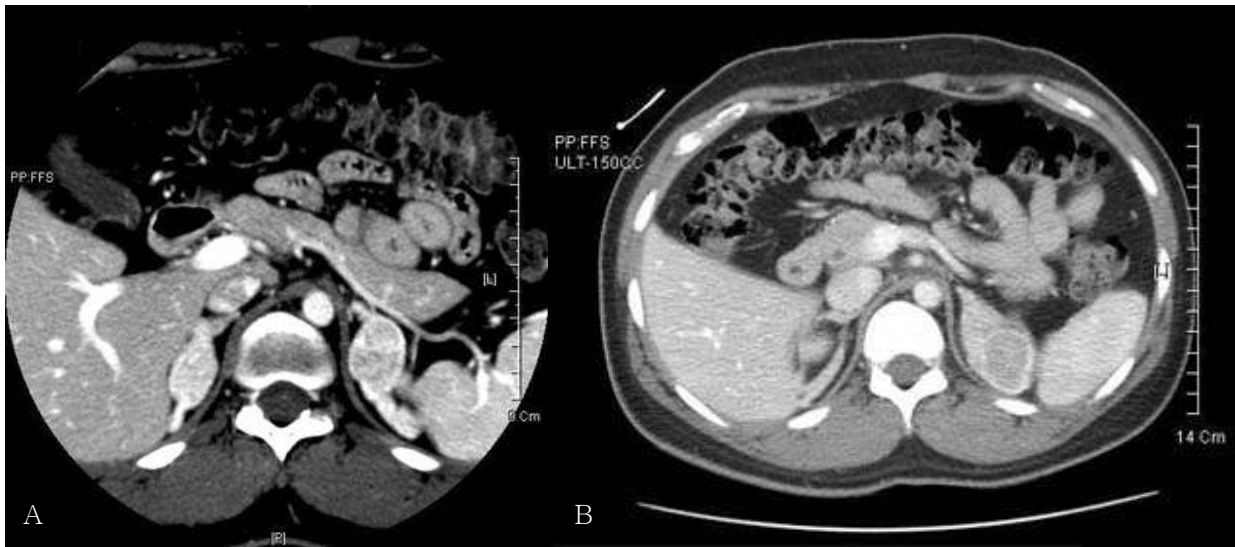

Fig. 1. Abdominal computed tomography (CT) of case 1. A) Abdominal CT performed at the age of 18 years. Abdominal CT showed the presence of multiple bilateral adrenal masses. B) Abdominal CT performed at the age of 20 years. Abdominal CT showed that adrenal masses on both sides were increased in size.

revealed a pH level of 7.36, HCO_3^- 13 mEq/L, base excess -10 mEq/L, and Na^+ 109 mEq/L. He was diagnosed as salt-losing 21-OHD CAH. Hydrocortisone and fludrocortisone therapy had begun. Electrolytes were normalized and vomiting was resolved. Thereafter the level of Na^+ was normalized. However at the age of 20 years, his height was 145 cm (less than 3 percentile). Abdominal CT performed at the age of 18 years (July 30, 2004) revealed the presence of multiple bilateral adrenal masses (possibly adenoma). The size of his right adrenal mass was 2.4×1.3 cm and the size of left adrenal masses were 2.7×1.7 cm and 2.3×1.9 cm with adrenal hyperplasia. Follow-up abdominal CT was performed at the age of 20 years (Fig. 1). Abdominal CT showed that both adrenal masses on both sides were increasing in size. The size of his right adrenal mass was 3.0×1.8 cm, and the size of his left adrenal masses were 3.3×2.4 cm and 3.0×2.6 cm. Bilateral adrenalectomy was performed at the age of 20 years.

2. Case 2

A female neonate presented with ambiguous genitalia at birth suggesting salt-losing CAH. Hydrocortisone and fludrocortisone were initiated. When she



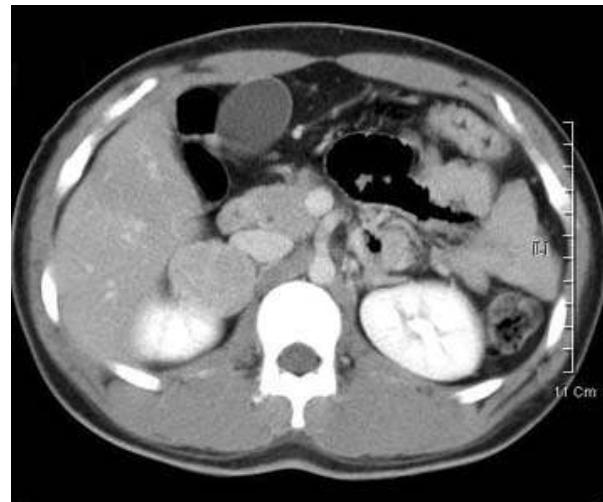

Fig. 2. Abdominal computed tomography (CT) of case 2. Abdominal CT performed at the age of 11 years. Abdominal CT showed a 3.5×4.0 cm mass in the right adrenal gland.

was at the age of 3 years, vaginoplasty and clitoroplasty were performed. At the age of 11, she showed breast budding and pubic hair. Masculine voice and virilization were also present. Abdominal CT performed at the age of 11 years showed a 3.5×4.0 cm mass in her right adrenal gland (Fig. 2). Adrenal mass was assumed to be an adrenal adenoma. Right adrenalectomy was performed at the age of 12 years.

3. Case 3

A female neonate showed ambiguous genitalia at birth. She was diagnosed as having 21-OHD CAH. Hydrocortisone and fludrocortisone administration was carried out during follow-up and vaginoplasty and clitoroplasty were performed at the age of 4 years. When she was 11 years old and 12 years old, abdominal CTs were performed due to her virilization including hirsutism and masculine voice. They revealed adrenal hyperplasia without change in size. There was no remarkable finding of her adrenal mass

4. Case 4

A male neonate was admitted to medical attention at 1 month of age with poor oral intake and diarrhea. He was diagnosed with renal tubular acidosis type IV. He was discharged after his oral intake and diarrhea improved. He was admitted to Kyunghee medical center at 5 months of age with poor oral intake and vomiting. Laboratory evaluation revealed a pH level of 7.35, HCO_3^- 14 mEq/L, base excess -9 mEq/L, and Na^+ 119 mEq/L. During follow-up, he was diagnosed with CAH. Hydrocortisone and fludrocortisone medication was initiated. After his medication had begun, the level of Na was normalized. During follow-up, subdural hematoma and lymphangioma over his right calf developed and was surgically removed. Medication was stopped on his parents' request and since the age of six, he showed secondary growth such as hyperpigmentation, hirsutism, large penis, and pubic hair. Abdominal CT performed at the age of 14 years revealed the presence of adrenal masses (Left adrenal gland: 2.0×1.4 cm & 1.2×1.3 cm, Right adrenal gland: 1.1×1.2 cm). Since there was no change in the size of adrenal mass, adrenalectomy was not performed.

Discussion

CAH describes a group of autosomal recessive condition in which deletions or mutations of the cytochrome P450 21-hydroxylase gene result in glucocorticoid

and/or mineralocorticoid deficiency⁶. In 95% of cases, 21-OHD is responsible for the disease⁷. Here, epidemiology, genetics, pathophysiology, clinical features, and the management of CAH will be reviewed as follows.

Data from several neonatal screenings show that CAH due to 21-OHD is not uncommon. Incidence varies according to ethnicity and geographical area. The overall incidence of classical 21-OHD is 1:10,000–1:15,000 in most reported populations⁸.

The 21-hydroxylase gene CYP21A2 is located on chromosome 6p21.3 within the HLA histocompatibility complex⁹. Two highly homologous 21-hydroxylase genes exist; CYP21A2 and CYP21A1P, of which CYP21A2 codes for the active 21-hydroxylase and CYP21A1P is an inactive pseudogene. More than 90% of mutations of the active CYP21A2 gene are generated by recombinations between the active and the inactive pseudogene¹⁰. Proximity to the HLA histocompatibility complex is a cause of high rate of recombination.

The pathophysiology of CAH due to 21-OHD is closely linked to the degree of enzyme deficiency⁶. The biosynthesis of cortisol is regulated by negative feedback on hypothalamic corticotropin-releasing hormone (CRH) and pituitary adrenocorticotropic hormone (ACTH) secretion. A defect in cortisol biosynthesis leads to a compensatory increase in hypothalamic and pituitary secretion of CRH and ACTH. This stimulates the adrenal cortex and results in the pathological correlative of hyperplastic adrenal glands. Cortisol and aldosterone biosynthesis are compromised because of an insufficient enzymatic conversion.

The consequence of 21-OHD is a state of hypocortisolism, hypoaldosteronism, and hyperandrogenism combined with catecholamine deficiency and several metabolic disturbances. Metabolic defects result in insulin resistance, metabolic syndrome, and infertility⁶. Endogenous glucocorticoids are essential for the development and continuing regulation of the adrenal medulla, synthesizing epinephrine and norepinephrine. Without cortisol, the organogenesis of the adrenal medulla is severely disturbed and the consequence is

catecholamine deficiency, mainly comprising a lack of epinephrine¹¹.

CAH is classified as classic, the severe form, or non-classic, the mild or late-onset form. Classic CAH is subclassified as the salt-losing or non-salt-losing (simple virilizing). Non-classic CAH is subclassified as the late-onset form or cryptic form. Salt-losing CAH is a severe form with a concurrent defect in aldosterone biosynthesis. Non-salt-losing CAH is a form with apparently normal aldosterone biosynthesis. Non-classic CAH may be asymptomatic or may be associated with signs of androgen excess developing during childhood or at puberty.

The classic forms are characterized by a congenital decrease of cortisol and aldosterone secretion and an increase in androgen biosynthesis. All female infants with classic CAH due to 21-OHD typically have ambiguous genitalia at birth because of exposure to high concentrations of androgens in the uterus. The internal genitalia are normal, including uterus, fallopian tubes, and ovaries; Wolffian duct structures are not present. Boys with 21-OHD may show completely normal external genitalia. Boys with classic CAH have no signs of CAH at birth, except subtle hyperpigmentation and possible penile enlargement. Thus, the age at diagnosis in boys varies according to the severity of aldosterone deficiency. Up to 2/3 of patients suffering from classic 21-OHD have insufficient aldosterone biosynthesis leading to salt-losing episodes after birth and later on¹². Boys with the salt-losing form typically present at 7–14 days of life with vomiting, weight loss, lethargy, dehydration, hyponatraemia, hyperkalaemia, and can present shock.

Patients with non-classic CAH do not have cortisol deficiency, but instead have manifestations of hyperandrogenism, generally later in childhood or in early adulthood^{13, 14}. There is no prenatal virilization. Post-natal presentation usually becomes obvious in the peri-pubertal period. Manifestations include premature pubarche, tall stature, advanced bone age, menstrual irregularities, infertility, hirsutism and acne.

CAH due to 21-OHD can be diagnosed in newborn screening programs by screening for 17-hydroxyprogesterone in dried blood spots. Today, most cases of classical 21-OHD are diagnosed with this tool. A high concentration of 17-hydroxyprogesterone in a randomly timed blood sample is diagnostic of classic 21-OHD.

The gold standard for diagnosis of CAH is a corticotropin stimulation test, with measurement of 17-hydroxyprogesterone at 60 min. A stimulated concentration of 17-hydroxyprogesterone higher than 45 nmol/L is diagnostic of 21-OHD.

The aim of medical treatment in 21-OHD is to suppress adrenal androgens sufficiently without impairing growth, while allowing for normal pubertal development and fertility.

In classic CAH, glucocorticoids are given in doses sufficient to suppress excessive secretion of CRH and ACTH without total suppression of the hypothalamic-pituitary-adrenal. Physiological cortisol secretion rates are about 6–8 mg/m²/day^{15–17}. To achieve these goals, the glucocorticoid doses have to exceed the physiological cortisol secretion rate, using doses of 12–18 mg/m² hydrocortisone daily divided into two or three doses¹⁰. Hydrocortisone is the glucocorticoid of choice during childhood¹⁸.

Mineralocorticoid replacement is achieved with fludrocortisone. Fludrocortisone was administered in cases of salt-losing manifestation and elevated plasma renin activity, to decrease glucocorticoid doses, or according to the genotype¹⁹. The use of fludrocortisone in patients with non-salt-losing classic CAH allows management with lower doses of glucocorticoid and improves linear growth^{18–20}. Infants with the salt-losing form of 21-OHD require mineralocorticoid (fludrocortisone, usually 0.1–0.2 mg) and sodium chloride supplements (1–2 g daily; 1 g NaCl contains 17 mEq of sodium) in addition to glucocorticoid treatment.

Many patients with the non-classic CAH do not need treatment. Treatment is indicated only for those with symptoms and aims to reduce hyperandrogen-

nism¹⁸⁻²⁰).

CAH constitutes a continuum of disorders that affect patients throughout their lives (Table 2). A variety of clinics involving close interaction between paediatric, reproductive, adult endocrinologists, and clinical psychologists experienced in psychosexual counselling will be necessary for patients with CAH²¹⁻²⁴.

The development of adrenal adenoma or carcinoma in patients with CAH is rare; the etiology is not clear. However, the incidence of adrenal masses appears to be higher in CAH patients and in heterozygotes than in the general population³. Recent reports have revealed a high prevalence of small adrenal tumors in patients with untreated 21-OHD CAH^{3, 4}. Histological types of adrenal tumor include adenoma, myelolipoma, and hemangioma²⁵. Rarely, virilizing adrenal carcinoma has been found in patients with CAH, but most adrenal masses in children with CAH are benign⁵. The pathogenesis of adrenal tumor in patients with 21-OHD CAH is thought to be related to a consequence of ACTH hypersecretion, which results from the lack of glucocorticoid synthesis²⁶. Avoidance of high steroid dose is likely to result in insufficient suppression

of corticotropin stimulation²⁷. The importance of compliance with medications is emphasized. Chronic poor compliance to therapy appears to be associated with the development of the tumor. Therefore patients with 21-OHD CAH should maintain steroid medication to avoid the appearance of adrenal tumor. Follow-up imaging may help to discover the appearance of adrenal tumor in patients with long-term management of 21-OHD CAH.

There has been much improvement during the past 50 years in the understanding of CAH, and the management with CAH continues to improve. Furthermore new medical strategies that offer the prospect of an improved outcome continue to evolve. However, patients with 21-OHD CAH should maintain steroid medication to avoid the appearance of adrenal tumor, to improve its symptoms, and to normalize electrolyte disorder, particularly hyponatremia.

References

- 1) White PC: Congenital adrenal hyperplasias. *Best Pract Res Clin Endocrinol Metab* **15**:17-41, 2001
- 2) Wilkins L, Lewis RA, Klein R, Rosenberg E: The suppression of androgen secretion by cortisone in a case of congenital adrenal hyperplasia. *Bull Johns Hopkins Hosp* **86**:249-252, 1950
- 3) Jaresch S, Kornely E, Kley HK, Schlaghecke R: Adrenal incidentaloma and patients with homozygous or heterozygous congenital adrenal hyperplasia. *J Clin Endocrinol Metab* **74**:685-689, 1992
- 4) Ravichandran R, Lafferty F, McGinniss MJ, Taylor HC: Congenital adrenal hyperplasia presenting as massive adrenal incidentalomas in the sixth decade of life: report of two patients with 21-hydroxylase deficiency. *J Clin Endocrinol Metab* **81**:1776-1779, 1996
- 5) Lightner ES, Levine LS: The adrenal incidentaloma. A pediatric perspective. *Am J Dis Child* **147**:1274-1276, 1993
- 6) Merke DP, Bornstein SR: Congenital adrenal hyperplasia. *Lancet* **365**:2125-2136, 2005
- 7) Bachelot A, Plu-Bureau G, Thibaud E, Laborde K, Pinto G, Samara D, Nihoul-Fikenti C, Kuttann F, Polak M, Touraine P: Long-term outcome of patients with congenital adrenal hyperplasia due to 21-hydroxylase deficiency. *Horm Res* **67**:268-276, 2007
- 8) Therrell BL: Newborn screening for congenital

Table 2. Transitional Care of Patients with Congenital Adrenal Hyperplasia

Age	Clinical issues
Birth to 8 years	Early diagnosis Gender determination Surgical management Growth and development Prevention of hypoglycemia and adrenal crisis
8-16 years	Growth and development Puberty Psychosexual features Adherence
≥ 16 years to adulthood	Polycystic ovary (female) Hirsutism (female) Adrenal rest Fertility Psychosexual features Obesity Insulin resistance Cardiovascular complications Osteoporosis

- adrenal hyperplasia. *Endocrinol Metab Clin North Am* **30**:15–30, 2001
- 9) Levine LS, Zachmann M, New MI, Prader A, Pollack MS, O'Neill GJ, Yang SY, Oberfield SE, Dupont B: Genetic mapping of the 21-hydroxylase-deficiency gene within the HLA linkage group. *N Engl J Med* **299**:911–915, 1978
 - 10) White PC, Tusie-Luna MT, New MI, Speiser PW: Mutations in steroid 21-hydroxylase (CYP21). *Hum Mutat* **3**:373–378, 1994
 - 11) Merke DP, Chrousos GP, Eisenhofer G, Weise M, Keil MF, Rogol AD, Van Wyk JJ, Bornstein SR: Adrenomedullary dysplasia and hypofunction in patients with classic 21-hydroxylase deficiency. *N Engl J Med* **343**:1362–1368, 2000
 - 12) Pang S, Shook MK: Current status of neonatal screening for congenital adrenal hyperplasia. *Curr Opin Pediatr* **9**:419–423, 1997
 - 13) Lebovitz RM, Pauli RM, Laxova R: Delayed diagnosis in congenital adrenal hyperplasia. Need for newborn screening. *Am J Dis Child* **138**:571–573, 1984
 - 14) Chrousos GP, Loriaux DL, Mann D, Cutler GB Jr: Late-onset 21-hydroxylase deficiency is an allelic variant of congenital adrenal hyperplasia characterized by attenuated clinical expression and different HLA haplotype associations. *Horm Res* **16**:193–200, 1982
 - 15) Kerrigan JR, Veldhuis JD, Leyo SA, Iranmanesh A, Rogol AD: Estimation of daily cortisol production and clearance rates in normal pubertal males by deconvolution analysis. *J Clin Endocrinol Metab* **76**:1505–1510, 1993
 - 16) Linder BL, Esteban NV, Yergey AL, Winterer JC, Loriaux DL, Cassorla F: Cortisol production rate in childhood and adolescence. *J Pediatr* **117**:892–896, 1990
 - 17) Metzger DL, Wright NM, Veldhuis JD, Rogol AD, Kerrigan JR: Characterization of pulsatile secretion and clearance of plasma cortisol in premature and term neonates using deconvolution analysis. *J Clin Endocrinol Metab* **77**:458–463, 1993
 - 18) Clayton PE, Miller WL, Oberfield SE, Ritz EM, Sippell WG, Speiser PW, ESPE/ LWPE CAH Working Group: Consensus statement on 21-hydroxylase deficiency from the European Society for Paediatric Endocrinology and the Lawson Wilkins Pediatric Endocrine Society. *Horm Res* **58**:188–195, 2002
 - 19) Riepe FG, Krone N, Viemann M, Partsch CJ, Sippell WG: Management of congenital adrenal hyperplasia: results of the ESPE questionnaire. *Horm Res* **58**:196–205, 2002
 - 20) Azziz R, Dewailly D, Owerbach D: Clinical review 56: Nonclassic adrenal hyperplasia: current concepts. *J Clin Endocrinol Metab* **78**:810–815, 1994
 - 21) Blum RW: Transition to adult health care: setting the stage. *J Adolesc Health* **17**:3–5, 1995
 - 22) Watson AR: Non-compliance and transfer from paediatric to adult transplant unit. *Pediatr Nephrol* **14**:469–472, 2000
 - 23) Kruse B, Riepe FG, Krone N, Bosinski HA, Kloehn S, Partsch CJ, Sippell WG, Münig H: Congenital adrenal hyperplasia – how to improve the transition from adolescence to adult life. *Exp Clin Endocrinol Diabetes* **112**:343–355, 2004
 - 24) Hughes IA: Congenital adrenal hyperplasia: transitional care. *Growth Horm IGF Res* **14**(Suppl A):S60–S66, 2004
 - 25) Ravichandran R, Lafferty F, McGinniss MJ, Taylor HC: Congenital adrenal hyperplasia presenting as massive adrenal incidentalomas in the sixth decade of life: report of two patients with 21-hydroxylase deficiency. *J Clin Endocrinol Metab* **81**:1776–1779, 1996
 - 26) Wang J, Bissada MA, Williamson HO, Yakout H, Bissada NK: Adrenal tumors associated with inadequately treated congenital adrenal hyperplasia. *Can J Urol* **9**:1563–1564, 2002
 - 27) Kurtulu S, Atabek ME, Keskin M, Patiroglu TE: Adrenocortical adenoma associated with inadequately treated congenital adrenal hyperplasia. *J Pediatr Endocrinol Metab* **16**:1311–1314, 2003